Effects after use of laser therapy for vulvovaginal atrophy in a patient with lichen sclerosus: a case report

Sarah Bakir,¹ Heather Winn, MD,² Diane Elas, ARNP,² Colleen Stockdale MD MS²

Keywords: Laser therapy, lichen sclerosus, atrophic vaginitis, vulvovaginal atrophy, genitourinary syndrome of menopause

Abstract

Objective: Use of laser therapy has most recently been introduced as a non-invasive option for the treatment of genitourinary syndrome of menopause (GSM). Recent literature has shown promise in providing benefit for patients with symptoms of vulvovaginal atrophy (VVA) and stress urinary incontinence with minimal adverse effects. Despite this, the United States Food and Drug Administration has not cleared laser therapy for these specific indications given the lack of sufficient evidence to support safety and efficacy.

A case is presented of a patient with GSM in the setting of lichen sclerosus who was referred to a tertiary vulvovaginal disease clinic after worsening of symptoms after three laser therapy treatments. Patient data is protected by the Health Insurance Portability and Accountability Act of 1996.

The case presented demonstrates initial worsening of symptoms after treatment with laser therapy, with initial exam findings showing atrophic vaginitis, marked introital narrowing,

partial phimosis of the clitoral hood, and fusion of the labia minor and majora. The patient ultimately had complete resolution of post-laser therapy symptoms by one year after initial presentation. The case findings and follow-up are presented.

Conclusions: Despite case series and studies in the literature showing promise of the use of laser therapy for GSM and urinary incontinence, laser therapy is not currently FDA-approved for these indications. Large scale, long-term prospective randomized controlled data is necessary to provide data on the safety, efficacy, indications, and appropriate candidates for laser therapy.

¹University of Iowa Carver College of Medicine, Iowa City, Iowa

²Department of Obstetrics and Gynecology, University of Iowa Carver College of Medicine, Iowa City, Iowa

Please cite this paper as: Bakir S, Winn H, Elas D, Stockdale C. Effects after use of laser therapy for vulvovaginal atrophy in a patient with lichen sclerosus: a case report. Proc Obstet Gynecol. 2020;10(1):Article 12 [9 p.]. Available from: http://ir.uiowa.edu/ Free full text article.

Corresponding author: Sarah Bakir, University of Iowa Carver College of Medicine, Iowa City, Iowa. Email: sarah-bakir@uiowa.edu

Financial Disclosure: The authors report no conflict of interest.

Copyright: © 2020 Bakir et al. This is an open-access article distributed under the terms of the Creative Commons Attribution License, which permits unrestricted use, distribution, and reproduction in any medium, provided the original author and source are credited.

Introduction

With an aging population in the United States, the genitourinary syndrome of menopause (GSM) is becoming more prevalent, with up to 40-80% of postmenopausal women affected¹. GSM symptoms include decreased vaginal canal and introital caliber, decreased quality and elasticity of vaginal tissues, associated vaginal dryness. dyspareunia, and voiding dysfunction². These symptoms describe a progressive condition related to a hypoestrogenic state of genitourinary tissues seen after menopause. during lactation. associated with treatment for hormonedependent cancers. Current first-line therapies include vaginal moisturizers, topical or systemic estrogens, and Kegel exercises. Although estrogen therapy has proven benefit for GSM and vulvar vaginal atrophy (VVA), some patient populations may not be candidates³. Salvatore et al. demonstrated benefit of VVA symptoms with use of a fractional CO₂ laser through connective tissue remodeling. The study showed vaginal improvements of burning. itching, and dyspareunia at a 12-week follow-up with subsequent improvements in sexual health and quality of life⁴.

VVA, In addition to many postmenopausal females also suffer lichen from sclerosus. а benign, progressive dermatologic condition that affects the anogenital skin in the of cases. Vulvar lichen majority sclerosus (VLS) has a mean age of onset in the mid- to late-50s. Lichen sclerosus is marked by inflammation and epithelial thinning, leading to scarring and introital stenosis with

subsequent impacts on quality of life. Additionally, VLS is a risk factor for vulvar intraepithelial neoplasia squamous cell carcinoma, with lifetime estimated 2-6%⁵. risk Topical corticosteroids are the first-line therapy VLS. although other topical immunosuppressive agents, including tacrolimus. and rarelv systemic immunomodulating therapies have been described.

Laser therapies are reported to be a minimally invasive treatment option, and their proposed mechanism includes the creation of small epithelial and lamina propria wounds via laser-generated heat for the supposed regeneration tissues⁶. Studies have demonstrated dermal that the new collagen regeneration lasts at least 6 months after treatment⁷. In the treatment of GSM, two types of laser therapy are currently used: fractional micro-ablative infrared CO2 and non-ablative infrared lasers with an erbium-doped yttrium aluminum garnet medium (Er:YAG) gross lasers⁸. Histologic and examination of laser-treated vulvovaginal tissues has been shown to improve lubrication and tissue architecture, including rugae and superficial epithelium, resulting in tissue with qualities similar to estrogenized tissue⁹.

Despite the touted benefits of laser therapy, at present, vulvovaginal CO2 laser therapy is not approved by the United States Food and Drua Administration (FDA) for GSM, urinary incontinence. or lichen sclerosus indications. According to the FDA position statement, no guidelines exist regarding which patients should be

considered appropriate for this therapy¹⁰. In fact, in July 2018 the FDA warned against the use of these energybased devices for GSM and other vaginal rejuvenation/cosmetic purposes. citing adverse events including vaginal burns, scarring, and chronic pelvic pain ¹¹. The North American Menopause Society (NAMS) affirms, and states that while a promising emerging therapy, they "randomized, call for more prospective, sham-controlled trials of scope"12. adequate size and Additionally, the American College of Gynecologists Obstetricians and (ACOG) recommends that regarding vaginal cosmetic procedures, women must be informed that high-quality data about the safety, efficacy, and potential complications is lacking¹³.

Here we present the case of a patient with GSM in the setting of chronic lichen sclerosus who sought care with CO2 vaginal laser therapy.

Case Presentation

The case presented is a 65-year-old postmenopausal Caucasian female presenting to the vulvovaginal disease clinic at a tertiary care center for evaluation of dyspareunia, lower urinary tract symptoms, pelvic pain. and atrophic vaginitis. These symptoms developed three months after she received vaginal laser therapy with a fractional CO2 laser. Approximately 6 years prior, in 2012, the patient had experienced a tragic personal loss and subsequently developed pelvic pain, difficulty voiding, and dyspareunia in the setting of existing lichen sclerosus. After receiving pelvic floor physical therapy, vaginal dilator therapy, and biofeedback

therapy for several months. symptoms became more manageable. Under the guidance of her gynecologist, she underwent laser therapy for vaginal dryness and dyspareunia in an effort to improve "vaginal tissue health" with a local urologist. She received three treatments in total from 12/1/2017 through 3/28/2018, with her last treatment approximately three months prior to presentation for care. The patient noted that during the three treatments. she had worsening symptoms, including urge incontinence symptoms, voiding 20-25 times per day, 3-4 times nocturia nightly, significant mid-void dysuria beginning after the first treatment. She also reported frequent vaginal itching and severe sharp pains during intercourse, which were not present prior to the laser treatments. She underwent cystoscopy with hvdrodistension without improvement in symptoms. She also tried medical therapy with oxybutynin for urge incontinence without improvement. For her vaginal symptoms, she tried vaginal estrogen cream although opted to discontinue use secondary to external irritation before seeking subsequent evaluation.

At her initial visit with the vulvovaginal disease clinic, her initial physical exam was remarkable for profound atrophic vaginitis with partial phimosis of the clitoral hood, and fusion of the anterior labia minora and majora. Her exam was notable for uniform hypopigmentation in a horseshoe distribution around the clitoris with associated loss of hair. There was severe introital narrowing, with ability to accommodate only one finger in diameter for examination. The levator ani muscles were tender to

palpation with high resting tone bilaterally, and the patient had significant discomfort on bimanual exam. Findings consistent with lichen sclerosus were identified as well (Image 1).

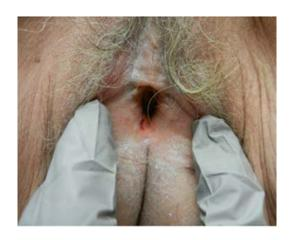

Image 1: Examination findings on initial presentation to vulvovaginal disease clinic

Additionally, she did have a vaginal yeast culture positive for Candida albicans which was treated with fluconazole addition in to initial treatment including estradiol cream and hydrocortisone butyrate ointment. She had negative urine analysis findings. Similarly, prior trials of topical to estrogen, the patient was unable to tolerate either topical medication due to subsequently irritation. and she discontinued use of both estradiol and hydrocortisone ointments. She was ultimately started on a compounded vaginal estrogen cream that tolerated. The patient was counseled on vulvovaginal skincare guidelines to minimize irritation and it was recommended that she also resume pelvic floor physical therapy, with the

goal to increase vulvar comfort and to resume sexual activity. The patient was seen by the urology team at the tertiary hospital, who recommended mirabegron for her urge urinary incontinence.

On follow-up three months later, the patient had much improved vulvar atrophy symptoms and improvement on exam with ability to tolerate small (circumference 2 inches) and mediumsized (circumference 3.5 inches) dilators. On exam, the areas hypopigmentation present initially were improved and although levator ani muscle tone remained elevated, the patient did not experience pain on palpation. Additionally, physical exam demonstrated decreased irritation at the posterior fourchette that was initially present on the first evaluation. Although the patient discontinued mirabegron, she continued working with her urologist and with pelvic floor physical therapy for treatment of urinary urgency (Image 2).

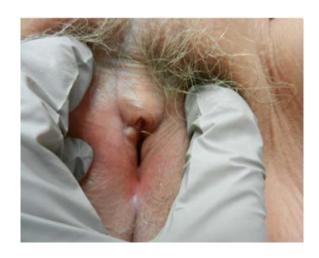

Image 2: Examination findings at three-month follow-up

By five months after initial presentation, the patient was able to tolerate the largest dilator size (circumference 4 inches) without discomfort. At her five-month follow-up visit, she also reported much improved day-to-day symptoms, with decreased pain, irritation, and urinary symptoms overall (Image 3).

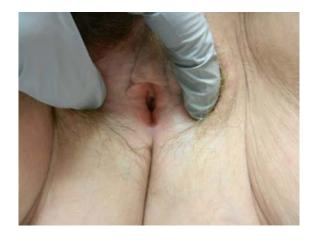

Image 3: Examination findings at fivemonth follow-up

By one year after initial presentation she reported resumption of sexual activity with improvement of pain symptoms. She had intermittent cultures positive for vaginal yeast infection with Candida parapsilosis, for which she fluconazole for treatment as needed. She additionally reported improvement of her urinary symptoms overall. The patient continued to be followed every 6 months in the vulvovaginal disease clinic for monitoring of lichen sclerosus. given the 2-6% risk of vulvar cancer to develop in the setting of VLS. She was followed for atrophic vaginitis and history of yeast vulvovaginitis as well.

Discussion

Since the introduction of laser therapy, many specialties have adopted its use for a wide variety of treatments. Studies performed to analyze the benefit of laser therapy for GSM and stress urinary incontinence treatment have shown promise in the treatment of GSM symptoms. In 2014, a study of 77 postmenopausal women with vulvovaginal atrophy used a 12-week (3 month) treatment program of vaginal laser. Prior to the study, 20 of the women avoided intercourse secondary to pain. Of those, 17 (85%) reported regaining a "normal sex life" after treatment¹⁴. Additionally, a 2016 study of 30 women showed that 25 (83%) of the participants gained an increase in comfortable dilator size at 3-month follow up. The study also demonstrated statistically significant improvements in pain, burning, itching, dryness, and dvspareunia¹⁵. Recent studies have demonstrated promise of lasers in treatment of stress urinary incontinence. In 2017, a study of 161 postmenopausal women with GSM evaluated the effect of an ablative fractional CO2 laser as alternative treatment for stress urinary incontinence. The laser treatment group showed significant improvement International Consultation on Incontinence Questionnaire-Urinary Incontinence Short Form (ICIQ-UI SF) scores and in 1-hour pad weight test at months, 24 months, and months¹⁶. Most recently, researchers conducted the first randomized controlled trial of 52 post-menopausal patients with biopsy-proven lichen sclerosus. Patients were randomized to receive either fractional CO2 laser treatment or clobetasol propionate for 6

months. Findings of the study concluded that laser therapy for lichen sclerosus was "noninferior to steroid therapy six months" after assessment using various patient- and physician-based scores¹⁷.

Despite these promising studies, however, laser therapy has not been cleared for these indications by the FDA, given the lack of large-scale and long-term evidence. Many of the studies currently in the literature have follow-up periods of 12 weeks, with few studies following patients to 12 months. Additionally, very little evidence exists indications. the criteria for candidates. standardization of technique, or adverse event Furthermore, the effects of laser therapy on surrounding pelvic organs, including the bladder, rectum, and pelvic nerves and vasculature, remain unknown. While there are case series and studies in the literature that provide evidence of the benefit for GSM and incontinence. many case reports also exist describing worsening symptoms related to scarring, fibrosis, and adhesions that result from laser therapy. Information on patient demographic variables, laser therapy technique and settings, and indications that are more likely to yield successful results remains scant.

In the case discussed here, we present a 65-year-old postmenopausal Caucasian female who sought care for worsening pelvic pain and atrophic vaginitis in the setting of lichen sclerosus following treatment with laser therapy. This patient had complete resolution of symptoms one year after initial presentation. The patient's atrophic vaginitis was complicated by lichen sclerosus, and she ultimately had

resolution of atrophic symptoms after starting compounded estrogen cream. While laser therapy is currently studied for treatment of atrophic vaginitis and incontinence. urinary it is considered adequate therapy for lichen sclerosus. Although topical steroid use is typically used in the management of lichen sclerosus, the patient was unable to tolerate a mid-potency topical steroid due to burning and irritation several hours after application. The mechanism through which this patient ultimately achieved symptom resolution remains unclear. It is possible that vulvovaginal laser therapy requires an initial period of symptom worsening during initial tissue injury, after which healing is ultimately achieved. It may be possible that patients need counseling on expectations worsening of new, symptoms before the end result is achieved. It may also be possible that patient's symptoms improved the compounded through the vaginal estrogen, and that her initial external irritation with other topical vaginal forms worsened her symptoms following tissue injury generated by laser therapy. This patient had previously been unable to several forms tolerate of estrogen before eventually working with an allergist to find a vaginal estrogen form that was non-irritating, likely due to fewer preservatives in the base of the estrogen cream. Similarly, the patient's mid-potency intolerance of cream may be due to preservatives or other chemical irritants in the base.

Conclusions

The patient presented in this case suffered initial worsening of her symptoms as well as the addition of new

urinary symptoms during and shortly after completing three vaginal laser therapy treatments. Laser therapy is currently not FDA-approved for GSM, incontinence, or lichen sclerosus, and no standardized guidelines exist to guide clinicians on which patients might benefit from therapy, rates complications, or standardized techniques for laser therapy. The current first-line therapy for atrophic vaginitis is topical estrogen cream, which is a treatment that is expensive and poorly reimbursed for this age group of patients in the United States. Additionally, topical estrogen cream requires frequent use for benefit, which contributes further to potential compliance issues.

While the patient presented here had improvement, there are other case reports of patients harmed by laser treatments in recent years. Further large scale, prospective, randomized controlled trials are necessary to provide safety and efficacy data to guide use of this potentially promising treatment option.

References

- 2. Portman DJ, Gass ML; Vulvovaginal Atrophy Terminology Consensus Conference Panel. Genitourinary menopause: syndrome of new terminology for vulvovaginal atrophy from the International Society for the Study of Women's Sexual Health and the North American Menopause Society. Maturitas. 2014 Nov;79(3):349-54. https://doi.org/10.1016/j.maturitas.2014. 07.013 Epub 2014 Aug 19. PMID: 25179577.
- Rahn DD, Carberry C, Sanses TV, Mamik MM, Ward RM, Meriwether KV, Olivera CK, Abed H, Balk EM, Murphy M; Society of Gynecologic Surgeons Systematic Review Group. Vaginal estrogen for genitourinary syndrome of menopause: a systematic review. Obstet Gynecol. 2014 Dec;124(6):1147-56.
 https://doi.org/10.1097/AOG.000000000000000000526
 PMID: 25415166; PMCID: PMC4855283.
- Salvatore S, Nappi RE, Zerbinati N, Calligaro A, Ferrero S, Origoni M, Candiani M, Leone Roberti Maggiore U. A 12-week treatment with fractional CO2 laser for vulvovaginal atrophy: a pilot study. Climacteric. 2014 Aug;17(4):363-9.
 https://doi.org/10.3109/13697137.2014.

 899347 Epub 2014 Jun 5. PMID: 24605832.
- Lee A, Fischer G. Diagnosis and Treatment of Vulvar Lichen Sclerosus: An Update for Dermatologists. Am J Clin Dermatol. 2018 Oct;19(5):695-706. https://doi.org/10.1007/s40257-018-0364-7. PMID: 29987650.

- Salvatore S, Pitsouni E, Del Deo F, Parma M, Athanasiou S, Candiani M. Sexual Function in Women Suffering From Genitourinary Syndrome of Menopause Treated With Fractionated CO₂ Laser. Sex Med Rev. 2017 Oct;5(4):486-494. https://doi.org/10.1016/j.sxmr.2017.07.0
 Epub 2017 Aug 23. PMID: 28843942.
- Ramsdell WM. Fractional carbon dioxide laser resurfacing. Semin Plast Surg. 2012 Aug;26(3):125-30. https://doi.org/10.1055/s-0032-1329414 PMID: 23904820; PMCID: PMC3580980.
- Alshiek J, Garcia B, Minassian V, Iglesia CB, Clark A, Sokol ER, Murphy M, Malik SA, Tran A, Shobeiri SA. Vaginal Energy-Based Devices. Female Pelvic Med Reconstr Surg. 2020 May;26(5):287-298. https://doi.org/10.1097/SPV.0000000000000000000000872 PMID: 32324684.
- 10. ACOG. The American College of Obstetricians Gynecologists. and Fractional Laser Treatment Vulvovaginal Atrophy and U.S. Food and Drug Administration Clearance: Position Statement May 2016. Reaffirmed 2018. https://www.acog.org/clinicalinformation/policy-and-positionstatements/positionstatements/2018/fractional-lasertreatment-of-vulvovaginal-atrophy-andus-food-and-drug-administrationclearance

- 11. FDA. U.S. Food & Drug Administration. FDA Warns Against Use of Energy-Based Devices to Perform Vaginal 'Rejuvenation' or Vaginal Cosmetic Procedures: FDA Safety Communication. July 30. 2018. https://www.fda.gov/medicaldevices/safety-communications/fdawarns-against-use-energy-baseddevices-perform-vaginal-rejuvenationor-vaginal-cosmetic
- 12. The North American Menopause Society (NAMS). The 2020 genitourinary syndrome of menopause position statement of The North American Menopause Society. Menopause. 2020 Sep;27(9):976-992. https://doi.org/10.1097/GME.000000000 0001609. PMID: 32852449.
- Committee on Gynecologic Practice, American College of Obstetricians and Gynecologists. ACOG Committee Opinion No. 378: Vaginal "rejuvenation" and cosmetic vaginal procedures. Obstet Gynecol. 2007 Sep;110(3):737-8. https://doi.org/10.1097/01.AOG.000026 3927.82639.9b PMID: 17766626.
- Salvatore S, Nappi RE, Parma M, Chionna R, Lagona F, Zerbinati N, Ferrero S, Origoni M, Candiani M, Leone Roberti Maggiore U. Sexual function after fractional microablative CO₂ laser in women with vulvovaginal atrophy. Climacteric. 2015 Apr;18(2):219-25. https://doi.org/10.3109/13697137.2014.975197 Epub 2014 Dec 16. PMID: 25333211.

- 16. González Isaza P, Jaguszewska K, Cardona JL, Lukaszuk M. Long-term effect of thermoablative fractional CO₂ laser treatment as a novel approach to urinary incontinence management in women with genitourinary syndrome of menopause. Int Urogynecol J. 2018 Feb;29(2):211-215. https://doi.org/10.1007/s00192-017-3352-1. Epub 2017 May 18. PMID: 28523400; PMCID: PMC5780538.
- 17. Burkett L, Siddique M, Zeymo A, Gutman R, Park A, Iglesia C. A randomized controlled trial of clobetasol propionate versus fractionated CO2 laser for the treatment of lichen sclerosus (CURLS) [abstract]. In: 46th Annual Scientific Meeting of the Society of Gynecologic Surgeons; 2020 Mar 29-Apr 1; virtual. American Journal of Obstetrics and Gynecology; 2020. Abstract 09. https://doi.org/10.1016/j.ajog.2019.12.03