A rare case of lethal campomelic dysplasia

Ahmad El-Sheikhah, Mahy Mohsen, Sief El-Eslam A. Ali, Rasha Taher, Armia Michael, Shymaa S. Ali, Ahmad A. Radwan, Ahmed M. Abbas

Keywords: Campomelic dysplasia, skeletal anomalies, congenital malformations

Abstract

Campomelic dysplasia is a rare and mostly lethal congenital malformation. It is known as an autosomal dominant disorder due to mutations in SOX9, a member of the SOX (SRY-related HMG box) gene family. Here we report a case of a 26 years old primigravida married for 3 years with a history of consanguinity. She was impregnated by intracytoplasmic sperm injection (ICSI) due to male factor infertility. This mostly lethal skeletal anomaly was diagnosed by detailed ultrasonography in the late second trimester. She underwent an induction of labor termination due to intrauterine fetal demise.

¹Fetal Medicine Unit, Department of Obstetrics and Gynecology, Cairo University, Cairo, Egypt ²Department of Obstetrics and Gynecology, Faculty of Medicine; Assiut University, Assiut, Egypt

³Faculty of Medicine; Assiut University, Assiut, Egypt

Introduction

Campomelic dysplasia (CD) is mostly lethal skeletal malformation syndrome characterized by abnormal curving of the long bones. It is believed to be an autosomal dominant genetic trait and the mutation is located at 17 q 24.3 – q 25.1.2

It is characterized by macrocephaly, mid-face hypoplasia, hip dislocation, bowed femora and tibiae campomelia), talipes, missing pairs of ribs, narrow thorax and respiratory distress. In addition, hydrocephalus, hydronephrosis, and congenital heart disease (ventriculoseptal defect. atrioseptal defect, aortic stenosis, and/or tetralogy of Fallot) are also present.3 Another feature of CD is male-to-female sex reversal, which occurs in about twothirds of patients with an XY karvotype.³ Antenatal ultrasound scanning at about 18 to 20 weeks of gestation permits the

Please cite this paper as: El-Sheikhah A, Mohsen M, Ali SEA, Taher R, Michael A, Ali SS, Radwan AA, Abbas AM. A rare case of lethal campomelic dysplasia. Proc Obstet Gynecol. 2018;8(1): Article 4 [6 p.]. Available from: http://ir.uiowa.edu/pog/

Corresponding author: Ahmed M. Abbas, MD, Department of Obstetrics and Gynecology, Assiut University, Assiut, Egypt; Woman's Health Hospital, 71111, Assiut, Egypt, Cellular: +20 1003385183; Tel: +20882414698; email: bmr90@hotmail.com

Financial Disclosure: The authors report no conflict of interest.

Copyright: © 2017 El-Sheikhah et al. This is an open-access article distributed under the terms of the Creative Commons Attribution License, which permits unrestricted use, distribution, and reproduction in any medium, provided the original author and source are credited.

detection of large number of major fetal structural anomalies.⁴

A considerable proportion of males intracytoplasmic requiring sperm injection (ICSI) have a very low sperm count, which is associated with a greater risk of chromosomal abnormalities.5 Spermatozoa selection for ICSI is typically motility based on and morphology without attributes. information about the chromosomal status.6

In children born after standard in vitro fertilization (IVF) and ICSI, the rate of major congenital malformations around 4%. The most common congenital malformations associated children with ICSI conceived urogenital malformations, especially hypospadias, as well as cardiac defects, tracheo-esophageal fistula, and renal malformations.8

Herein, we present a rare case of campomelic dysplasia diagnosed at 27 weeks in pregnancy achieved by ICSI.

Case presentation

A 26-year-old primigravida married for 3 year with a history of consanguinity (first cousin) conceived after ICSI due to male factor infertility. The patient was referred to our tertiary fetal medicine unit for a sonogram at 27 weeks gestation. The ultrasound scan revealed the presence of shortened fetal extremities with possible fractures in all four distal long bones.

The patient had regular prenatal care

visits at a primary health care unit, where her obstetrician suspected fetal congenital anomalies and referred her to our specialized unit.

Ultrasound findings showed a male fetus with average biometry for 27 weeks gestation. The fetus showed short radius and ulna (Figure 1A), hypoplastic scapula, small thoracic cavity (Figure 1B), bilateral bowing of the femurs (Figure 1C), mild unilateral ventriculomegaly, low-set ears and kyphoscoliosis. The umbilical cord showed an umbilical vein varix by Doppler evaluation (Figure 1D).

One week later, the patient presented with absent fetal movement. Ultrasound examination revealed occurrence of intrauterine fetal death (IUFD). After counseling, the patient elected to undergo induction of labor. Informed written consent was obtained from the patient and her husband, and medical induction of labor was done at 28 weeks using vaginal misoprostol, 50 mcg every 6 hours, until delivery occurred.

Physical examination of the neonate revealed dysmorphic features including four shortened limbs with prominent bowing of the lower extremities. Distortion of the cervical vertebral bodies was also noted, as were hypoplastic scapula and small chest cavity. A medical genetic consultation was obtained preliminary and а diagnosis of CD was made. Cytogenetic study was not possible as the fetus was too macerated.

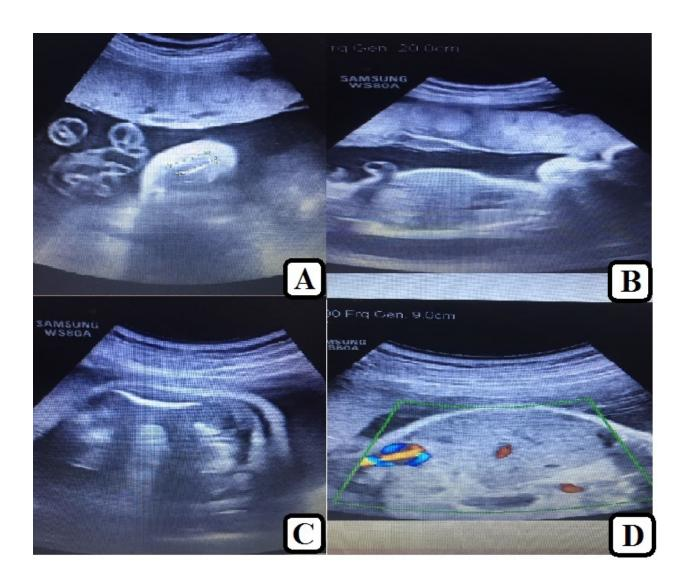

Figure 1: Ultrasound and Doppler evaluation of the fetus at 27 weeks gestation showing the following abnormalities. 1A: Short radius and ulna, 1B: Small bell shaped thorax, 1C: Short bowed femur and 1D: Umbilical vein varix.

Discussion

In several countries, prenatal diagnosis achieved by ultrasound scan is now a regular part of prenatal care. Ultrasonographic evaluation has been reported to identify 26.2% of fetuses having isolated malformations 66.0% of fetuses having multiple malformations.9

One type of skeletal dysplasia, CD is a rare and mostly lethal condition observed with an incidence of 0.05-1.6 in 10,000 live births. It is known as an autosomal dominant disorder. A definitive reason why this alteration happens in the gene is still unknown. The term "campomelic" refers to the angulations of long bones.

Characteristic features of CD are

skeletal hypoplasia and anomalies affecting the face, head, scapulae, spine, pelvis, and upper and lower limbs. The head is macrocephalic with a flattened face and nasal bridge, high forehead, low-set ears often hypertelorism. associated deafness. philtrum, small mouth, long micrognathia.3 Cardiac diseases like ventricular and atrial septal defects, tetralogy of Fallot, and patent ductus arteriosus can also be detected. In addition. а group of respiratory anomalies that includes lungs and chest of a small size, narrow air-passages, laryngomalacia tracheomalacia, associated with cleft palate. micrognathia, and hypotonia may be present.11

The skeletal features that were the most prominent characteristics of CD as presented in our case including hypoplastic scapula, bilateral bowing of femurs, a small thoracic cavity and kyphoscoliosis.

Most cases of CD are caused by heterozygous de novo mutations of the SOX9 gene at the chromosome 17q24.3-q25.1.2 The modification of the SOX9 gene cause defected may development the of testes undersupplied male hormones. There is no sex discrimination, as the male-tofemale ratio of campomelic dysplasia incidence is 1:1; however, 75% of genotypic XY males show female or indefinite genitalia.3

To date there are only a few reports on the skeletal features of campomelic syndrome in the literature. To our knowledge, all reported cases of CD are the results of natural conception while in

our case this pregnancy was achieved by assisted reproductive technology. Even though the rate of congenital malformations after ICSI (and standard somewhat increased. increased risk of dominant mutations has been described. CD seems not previously to have been reported in infants conceived by ICSI.13 The most common congenital malformations associated with children born by ART techniques are urogenital malformations, especially hypospadias, as well as by cardiac defects, tracheoesophageal fistula, and renal malformations.8 Campomelic dysplasia has not previously been reported in ICSI conceived children.

With the diagnosis of this lethal malformation, couples and physicians are faced with both medical and moral decisions. Furthermore. newborn prognosis may be compromised by the timing of the diagnosis. These problems are common with the detection of any potentially severe and lethal malformation. How the news of a lethal malformation is handled depends on the moral and religious views of the parents as well as the legal and cultural mores concerning induced abortion in the society in which they live.

A high percentage of neonates with CD will die tragically from respiratory compromise in the neonatal period. If an infant survives the first 28 days, it may additionally be plagued by feeding problems, failure to grow normally and central nervous system developmental disorders, including developmental delay and mental retardation. The decision to terminate may be difficult for parents, especially in cases in which

pregnancy was achieved after a long period of infertility and by using ICSI techniques. However, in our case the decision to terminate was simplified by the occurrence of IUFD.

Conclusion

To our knowledge, ours is the first case of campomelic dysplasia after ICSI conception reported in literature.

References

- Wagner T, Wirth J, Meyer J, Zabel B, Held M, Zimmer J, Pasantes J, Bricarelli FD, Keutel J, Hustert E, Wolf U, Tommerup N, Schempp W, Scherer G. Autosomal sex reversal and campomelic dysplasia are caused by mutations in and around the SRY-related gene SOX9. Cell. 1994 Dec 16;79(6):1111-20. https://doi.org/10.1016/0092-8674(94)90041-8 PubMed PMID: 8001137.
- Gordon CT, Tan TY, Benko S, Fitzpatrick D, Lyonnet S, Farlie PG. Long-range regulation at the SOX9 locus in development and disease. J Med Genet. 2009 Oct;46(10):649-56. https://doi.org/10.1136/jmg.2009.068361 Epub 2009 May 26. PubMed PMID: 19473998.
- 3. Massardier J, Roth P, Michel-Calemard L, Rudigoz RC, Bouvier R, Dijoud F, Arnould P. Combourieu D. Gaucherand P. Campomelic dysplasia: echographic suspicion in the first trimester of pregnancy and final diagnosis of two cases. Fetal Diagn Ther. 2008;24(4):452-7. https://doi.org/10.1159/000176299 Epub 2008 Nov 26. PubMed PMID: 19033726.
- Manning FA. The anomalous fetus. In Manning FA. Fetal medicine: principles and practice. Norwalk, CT: Appleton & Lange; 1995. p. 451.

- Aittomäki K, Wennerholm UB, Bergh C, Selbing A, Hazekamp J, Nygren KG. Safety issues in assisted reproduction technology: should ICSI patients have genetic testing before treatment? A practical proposition to help patient information. Hum Reprod. 2004 Mar;19(3):472-6. Epub 2004 Jan 29. https://doi.org/10.1093/humrep/deh100 PubMed PMID:14998938.
- Marchina E, Imperadori L, Speziani M, Omodei U, Tombesi S, Barlati S. Chromosome abnormalities and Yq microdeletions in infertile italian couples referred for assisted reproductive technique. Sex Dev. 2007;1(6):347-52. https://doi.org/10.1159/000111766 Epub 2008 Jan 18. PubMed PMID: 18391546.
- Källén B, Finnström O, Nygren KG, Olausson PO. In vitro fertilization (IVF) in Sweden: risk for congenital malformations after different IVF methods. Birth Defects Res A Clin Mol Teratol. 2005 Mar;73(3):162-9. https://doi.org/10.1002/bdra.20107 PubMed PMID: 15678490.
- 8. Bonduelle M, Wennerholm UB, Loft A, Tarlatzis BC, Peters C, Henriet S, Mau Victorin-Cederquist Α. Steirteghem A, Balaska A, Emberson JR, Sutcliffe AG. A multi-centre cohort study of the physical health of 5-year-old children conceived after intracytoplasmic sperm injection, in vitro fertilization and natural conception. Hum 2005 Feb;20(2):413-9. Reprod. https://doi.org/10.1093/humrep/deh592 Epub 2004 Dec 2. PubMed PMID: 15576393.
- Stoll C, Dott B, Alembik Y, Roth MP. Evaluation of routine prenatal diagnosis by a registry of congenital anomalies. Prenat Diagn. 1995 Sep;15(9):791-800. https://doi.org/10.1002/pd.1970150902 PubMed PMID: 8559748.

- Warman ML, Cormier-Daire V, Hall C, Krakow D, Lachman R, LeMerrer M, Mortier G, Mundlos S, Nishimura G, Rimoin DL, Robertson S, Savarirayan R, Sillence D, Spranger J, Unger S, Zabel B, Superti-Furga A. Nosology and classification of genetic skeletal disorders: 2010 revision. Am J Med Genet A. 2011 May;155A(5):943-68. https://doi.org/10.1002/ajmg.a.33909
 Epub 2011 Mar 15. PubMed PMID: 21438135; PubMed Central PMCID: PMC3166781.
- Ninomiya S, Yokoyama Y, Teraoka M, Mori R, Inoue C, Yamashita S, Tamai H, Funato M, Seino Y. A novel mutation (296 del G) of the SOX90 gene in a patient with campomelic syndrome and sex reversal. Clin Genet. 2000 Sep;58(3):224-7. https://doi.org/10.1034/j.1399-0004.2000.580310.x PubMed PMID: 11076045.

- Khoshhal K, Letts RM. Orthopaedic manifestations of campomelic dysplasia. Clin Orthop Relat Res. 2002 Aug;(401):65-74. https://doi.org/10.1097/00003086-200208000-00010 PubMed PMID: 12151884.
- Hansen M, Bower C, Milne E, de Klerk N, Kurinczuk JJ. Assisted reproductive technologies and the risk of birth defects--a systematic review. Hum Reprod. 2005 Feb;20(2):328-38. Epub 2004 Nov 26. https://doi.org/10.1093/humrep/deh593 PubMed PMID: 15567881.
- 14. Kuijpers TW, Ridanpää M, Peters M, de Boer I, Vossen JM, Pals ST, Kaitila I, Hennekam RC. Short-limbed dwarfism with bowing, combined immune deficiency, and late onset aplastic anaemia caused by novel mutations in the RMPR gene. J Med Genet. 2003 Oct;40(10):761-6. https://doi.org/10.1136/jmg.40.10.761

PubMed PMID: 14569125; PubMed Central PMCID: PMC1735290.